

**PennHIP Report**

Referring Veterinarian: Dr Zoran Djordjevich Email: carlsbad@mohnackyyvet.com	Clinic Name: Mohnacky Animal Hospital of Carlsbad Clinic Address: 2505 S. Vista Way Carlsbad, CA 92008 Phone: (760) 729-3330 Fax: (760) 729-2536
--	--

**Patient Information**

Client: la mesa, la mesa Patient Name: Scarlett Reg. Name: PennHIP Num: 153984 Species: Canine Date of Birth: 23 Mar 2020 Sex: Female Date of Study: 10 Mar 2021 Date of Report: 16 Mar 2021	Tattoo Num: Patient ID: 151607 Registration Num: Microchip Num: Breed: STANDARD POODLE Age: 12 months Weight: 46.8 lbs/21.2 kgs Date Submitted: 11 Mar 2021
--	--

**Findings**

Distraction Index (DI): Right DI = 0.34, Left DI = 0.37. Osteoarthritis (OA): <b>No radiographic evidence of OA for either hip.</b> Cavitation/Other Findings: No cavitation present.
---

**Interpretation**

Distraction Index (DI): The laxity ranking is based on the hip with the greater laxity (larger DI). In this case the DI used is 0.37.  
 OA Risk Category: The DI is between 0.31 and 0.49. This patient is at mild risk for hip OA.  
 Distraction Index Chart:



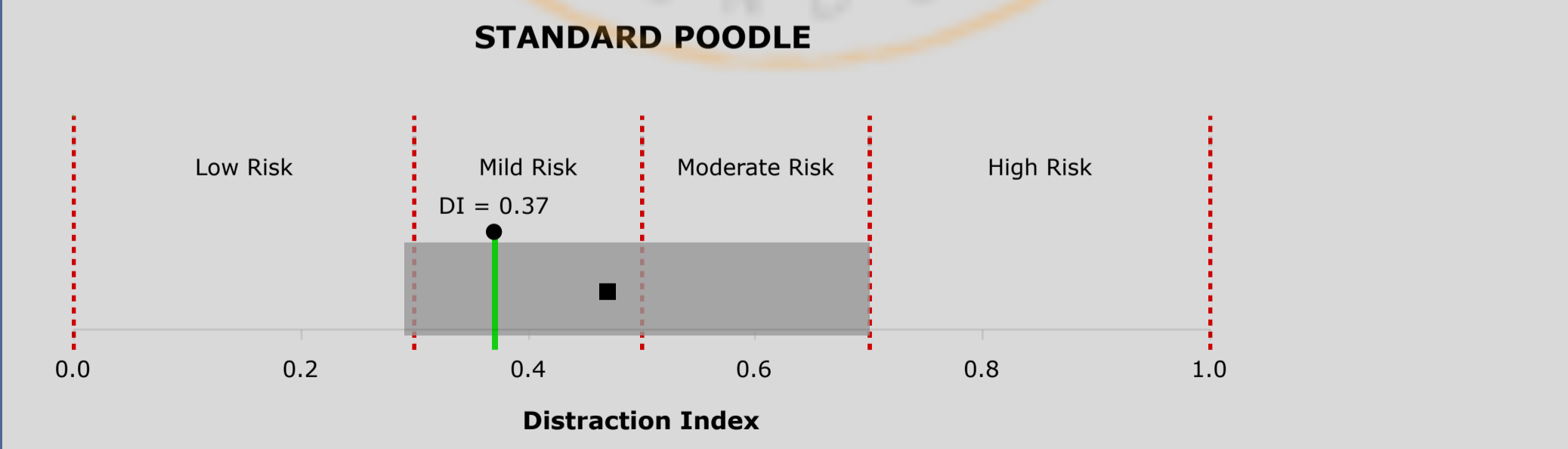

**BREED STATISTICS:** This interpretation is based on a cross-section of 4332 canine patients of the STANDARD POODLE breed in the AIS PennHIP database. The gray strip represents the central 90% range of DIs (0.29 - 0.70) for the breed. The breed average DI is 0.47 (solid square). The patient DI is the solid circle (0.37).

**SUMMARY:** The degree of laxity (DI = 0.37) falls within the central 90% range of DIs for the breed. This amount of hip laxity places the hip at a mild risk to develop hip OA. **No radiographic evidence of OA for either hip.**